

PEDIATRIC TRAUMATIC BRAIN INJURY: CURRENT PERSPECTIVES ON PATHOPHYSIOLOGY, CLINICAL MANAGEMENT, AND OUTCOMES

Hamdamova Farangiz Baxtiyor qizi

Student, Faculty: General Medicine – 1, Group: 232,
Samarkand State Medical University, Samarkand, Uzbekistan
Email: xamdamovafarangiz6@gmail.com

Nurullayeva Ruxshona Abdig'af for qizi

Student, Faculty: Pediatrics, Group: 211,
Samarkand State Medical University, Samarkand, Uzbekistan
Email: nurullaeva.ruxshona@icloud.com

Kenjaboyeva Sevinch Uktamboyevna

Student, Faculty: General Medicine – 2, 3rd Year,
Group: 306, Samarkand State Medical University, Samarkand, Uzbekistan
Email: skenjaboyeva3@gmail.com

Temirova Bakhora Khakim qizi

Student, Faculty: Pediatrics, Group: 219,
Samarkand State Medical University, Samarkand, Uzbekistan
Email: khakimovna1103@gmail.com

Abdiraxmanov Resul Jumamirot o'g'li

Student, Faculty: General Medicine – 1, Group: 313,
Samarkand State Medical University, Samarkand, Uzbekistan
Email: abdiraxmanovresul@gmail.com

Abstract

The "talk-and-deteriorate" phenomenon represents a critical subset of patients with initially mild traumatic brain injury (TBI) who experience rapid neurological decline after a period of apparent stability. Characterized by an initial Glasgow Coma Scale (GCS) score of 13–15 and a subsequent drop to ≤ 8 , this syndrome often involves a "lucid interval" masking evolving secondary brain injuries, including delayed intracranial hematomas and hemorrhagic progression of contusions. Pathophysiological mechanisms include excitotoxicity, ionic imbalance, inflammation, and coagulopathy, while risk factors such as advanced age, anticoagulant use, and preexisting comorbidities increase susceptibility. Clinical recognition relies on vigilant neurological monitoring, repeat neuroimaging, and timely intervention, with surgical decompression indicated for significant deterioration. Early identification and

standardized observation protocols are essential to improve outcomes in this high-risk population.

Keywords: Talk-and-deteriorate phenomenon, mild traumatic brain injury, delayed intracranial hematoma, secondary brain injury, lucid interval, hemorrhagic progression of contusions, neurological deterioration.

Introduction

The «talk-and-deteriorate» (or «talk-and-die») phenomenon remains one of the most clinically challenging scenarios in neurosurgery, representing a subset of patients who present with initially mild traumatic brain injury (TBI) but subsequently suffer rapid neurological decline (Chacón-Aponte, 2021; Kurimoto, 2021; Arnaout, 2025). First described by Reilly in 1975, the syndrome is defined by a patient with an initial Glasgow Coma Scale (GCS) score of 13–15 who is capable of verbal communication but later experiences a significant drop in consciousness to a GCS of 8 or less (Herbert, 2017; Karibe, 2017; Kurimoto, 2021; Arnaout, 2025). This clinical course often involves a «lucid interval,» a period of relative neurological stability ranging from minutes to days that masks an evolving secondary brain injury, primarily the development or expansion of a delayed intracranial hematoma (Chacón-Aponte, 2021; Arnaout, 2025). While the incidence of this phenomenon is relatively low, ranging from approximately 2.4% to 7.8% of head injuries, it carries a high risk of morbidity and mortality because the initial benign presentation can lead to decreased vigilance or monitoring failure by medical staff (Kim, 2018; Chacón-Aponte, 2021; Arnaout, 2025).

Pathophysiology of Delayed Neurological Deterioration

The biological mechanisms underpinning delayed neurological deterioration involve a complex interplay of secondary injury cascades that occur minutes to days after the initial impact (Park, 2008; Arnaout, 2025). Secondary injuries are parallel and interdependent cascades characterized by the failure of neuronal energy, excitotoxicity, inflammation, and blood-brain barrier disruption (Park, 2008). Central to this process is the loss of ionic homeostasis, particularly excessive calcium influx into neurons and axons, which initiates protein degradation and can lead to delayed axonal disconnection or «secondary axotomy» (Park, 2008). In the «talk-and-deteriorate» patient, these cellular events are often compounded by macroscopic changes such as «blossoming» contusions or delayed traumatic intracranial hematomas (DITCH) (Ratan, 2023; Hang, 2025). Hemorrhagic progression of contusions (HPC) is reported in approximately one-third of patients with mild TBI and contusions, often driven by microvascular rupture and the coalescence of perivascular hemorrhages (Polishchuk, 2020; Ziechmann, 2023).

Coagulopathy and Physiological Factors

Coagulopathy serves as a critical driver of deterioration, often manifesting as a TBI-associated systemic dysfunction distinct from standard trauma-induced coagulopathy (Herbert, 2017). The



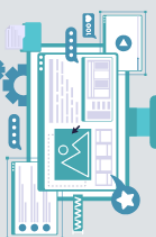

release of brain-derived microparticles (BDMPs) into the systemic circulation following even a minor injury can induce a procoagulant state followed by a consumptive hypocoagulable state, facilitating the expansion of intracranial bleeds (Herbert, 2017). Laboratory predictors of neurological aggravation include elevated white blood cell (WBC) counts, low hemoglobin levels, and prolonged activated partial thromboplastin time (aPTT) (Kim, 2018). In the elderly, anatomical changes such as brain atrophy increase the volume of the subdural space, which may initially buffer rising intracranial pressure (ICP), thereby lengthening the «lucid interval» while a hematoma expands (Karibe, 2017). Furthermore, post-traumatic hyperemia or hyperperfusion, potentially exacerbated by dysregulated hypertension or seizures, can lead to a malignant rise in ICP and subsequent brain stem herniation (Karibe, 2017; Kurimoto, 2021).

Clinical Presentation and Time Course

Patients exhibiting this phenomenon initially present with preserved consciousness and a verbal GCS component of 3 or higher, often appearing sensible or merely mildly disoriented (Chacón-Aponte, 2021). The onset of deterioration can be sudden or progressive, typically occurring within 4.5 to 30 hours post-injury in observed cohorts, though some cases of delayed posttraumatic acute subdural hematoma (DASH) have been reported up to 72 hours later (Karibe, 2017; Arnaout, 2025). Clinical signs of decline include a sudden loss of consciousness, new focal motor deficits, pupillary changes such as anisocoria, and the development of Cushing's reflex, which signals elevated ICP and impending herniation (Chacón-Aponte, 2021; Hang, 2025). Risk factors for rapid decline include older age (≥ 65 years), male sex, a history of falls, and the use of pre-injury anticoagulants or antiplatelet agents (Kim, 2018; Karibe, 2017; Arnaout, 2025).

Diagnostic Approach and Neuroimaging

Computed tomography (CT) is the established gold standard for detecting intracranial lesions, yet an initial normal CT scan does not entirely eliminate the risk of subsequent life-threatening complications (Engelen, 2009; Chacón-Aponte, 2021; Arnaout, 2025). In patients on anticoagulants, a negative initial scan may be followed by a devastating delayed subdural hematoma or intracerebral bleed (Hadjigeorgiou, 2014; Karibe, 2017; Arnaout, 2025). Repeat CT imaging is crucial for identifying radiological progression, such as the enlargement of contusions or the appearance of de novo hematomas (Polishchuk, 2020; Ziechmann, 2023). Key radiological markers predictive of deterioration include the thickness of a subdural or epidural hematoma (>5 mm), significant midline shift (>5 mm), and the compression or effacement of the basal cisterns (Kim, 2018). While routine repeat CT in neurologically stable patients is controversial, it is essential for those with high-risk factors or any subtle change in sensorium (Polishchuk, 2020; Hang, 2025).

Management and Monitoring Strategies

The primary objective is the prevention and early detection of secondary injuries through a stepwise escalation of interventions, including aggressive analgesia, sedation, and hyperosmolar therapy with mannitol to control elevated ICP (Ratan, 2023; Chacón-Aponte,



2021). For patients with mild to moderate head injury, a minimum observation period of 30 hours is recommended; this should be extended for those with additional risk factors (Arnaout, 2025). Patients over 65 with an International Normalized Ratio (INR) greater than 2.5 should be hospitalized for 48 hours of observation followed by a repeat CT scan (Hadjigeorgiou, 2014; Karibe, 2017). Continuous multimodal monitoring, including invasive ICP monitoring and blood pressure management, is vital for predicting a loss of intracranial balance (Karibe, 2017; Arnaout, 2025). In cases of significant clinical or radiological deterioration, rapid surgical decompression via craniotomy or craniectomy is the definitive intervention to prevent irreversible brain stem damage (Karibe, 2017; Ratan, 2023; Chacón-Aponte, 2021).

Prognosis and Outcomes

The prognosis for «talk-and-deteriorate» patients is often poor if surgical intervention is delayed, reflecting the severity of uncompensated brain damage (Chacón-Aponte, 2021; Arnaout, 2025). Nationwide data from Japan indicate that while aggressive treatment has reduced mortality in geriatric TBI patients, it has not always improved functional outcomes, leading to an increased percentage of dependent survivors (Yokobori, 2021). Factors most strongly associated with unfavorable outcomes include an initial low GCS score (≤ 8), the presence of intraventricular hemorrhage (IVH), traumatic subarachnoid hemorrhage (tSAH), and advanced age (Yokobori, 2021; Kurimoto, 2021). Conversely, early identification of hematoma progression followed by prompt surgical evacuation is vital for ensuring a more favorable recovery (Das, 2020; Ratan, 2023).

Conclusion

The «talk-and-deteriorate» phenomenon underscores the potentially deceptive nature of mild traumatic brain injury. Clinical stability during the first hours after trauma may mask devastating secondary injury processes, including hemorrhagic progression and malignant edema (Karibe, 2017; Chacón-Aponte, 2021). Successful management relies on a high index of suspicion, particularly in elderly or anticoagulated patients, and the rigorous use of serial neurological assessments and follow-up neuroimaging (Hadjigeorgiou, 2014; Arnaout, 2025). Standardizing observation protocols and integrating multimodal monitoring are essential steps toward improving outcomes in this vulnerable patient population (Hang, 2025; Arnaout, 2025).

References

1. Takeuchi, Youhei et al. “Multifactorial Biomarkers for “Talk and Deteriorate” after Head Trauma Identified Using Machine Learning.” *Neurologia medico-chirurgica* 65 (2025): 568 - 575.
2. Masanori, Kurimoto and Yamamoto Hiromichi. “‘Talk and Die’ with Potential Medicolegal Issue: A Case and Literature Review.” (2021).
3. Herbert, Joseph P. et al. “Coagulopathy in the Setting of Mild Traumatic Brain Injury: Truths and Consequences.” *Brain Sciences* 7 (2017): n. pag.
4. Arnaout, Mohamed M. et al. ““Talk and die” syndrome, a tragedy in traumatic brain injury: a cohort study.” *Journal of Medical Case Reports* 19 (2025): n. pag.



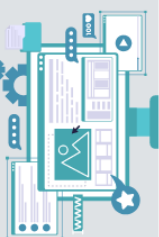

5. Yokobori, Shoji et al. "Treatment for Geriatric Traumatic Brain Injury: A Nationwide Cohort Study." *Journal of Nippon Medical School = Nippon Ika Daigaku zasshi* (2020): n. pag.
6. Hadjigeorgiou, Georgios F. et al. "Patients on Anticoagulants after a Head Trauma : Is a Negative Initial CT Scan Enough? Report of a Case of Delayed Subdural Haematoma and Review of the Literature." *Journal of Korean Neurosurgical Society* 55 (2014): 51 - 53.
7. Ziechmann, Robert et al. "Delayed Traumatic Intracerebral Hematoma: A Pathophysiological Classification and Literature Review." *Cureus* 15 (2023): n. pag.
8. Chanideh, Iran et al. "Factors influencing hematoma expansion in delayed brain CT scans of patients with traumatic epidural hematoma." *Journal of Injury and Violence Research* 16 (2024): 109 - 115.
9. Karibe, Hiroshi et al. "Clinical Characteristics and Outcome in Elderly Patients with Traumatic Brain Injury: For Establishment of Management Strategy." *Neurologia medico-chirurgica* 57 (2017): 418 - 425.
10. Bresler, Tamir E. et al. "Fatal neurological deterioration after minor head trauma in a patient with prior neurosurgical intervention: a gap in the brain injury guidelines?" *Trauma Surgery & Acute Care Open* 10 (2025): n. pag.
11. Pathak, Sami M et al. "Delayed presentation of traumatic supra- and infratentorial extradural hematoma: illustrative case." *Journal of Neurosurgery: Case Lessons* 6 (2023): n. pag.
12. Statham, Patrick et al. "Delayed deterioration in patients with traumatic frontal contusions." *Journal of Neurology, Neurosurgery & Psychiatry* 52 (1989): 351 - 354.
13. Ratan, Raj et al. "Factors determining the requirement of surgical intervention and prognosis in cases of traumatic bifrontal contusions: A prospective observational study." *Surgical Neurology International* 14 (2023): n. pag.
14. Das, Sukriti et al. "Asymptomatic Extradural Hematoma-Our Observation In DMCH." (2020).
15. Polishchuk, Mykola et al. "HEMORRHAGIC PROGRESSION OF CONTUSION IN PATIENTS WITH MILD TRAUMATIC BRAIN INJURY ON THE ROUTINE REPEAT HEAD COMPUTED TOMOGRAPHY." (2020).
16. Nagesh, Madhusudhan et al. "Role of repeat CT in mild to moderate head injury: an institutional study." *Neurosurgical focus* 47 5 (2019): E2 .
17. Hang, Liyang et al. "In-hospital unexpected cerebral herniation—New neurosurgical quality control standards: A case report." *Medicine* 104 (2025): n. pag.
18. Park, Eugene et al. "Traumatic brain injury: Can the consequences be stopped?" *Canadian Medical Association Journal* 178 (2008): 1163 - 1170.
19. Chacón-Aponte, Ariana Alejandra et al. "Talk and Die Syndrome: A Narrative Review." *Panamerican Journal of Trauma, Critical Care & Emergency Surgery* (2021): n. pag.
20. Engelen, Marc et al. "Delayed life-threatening subdural hematoma after minor head injury in a patient with severe coagulopathy: a case report." *Cases Journal* 2 (2009): n. pag.



21. Takeuchi, Youhei et al. “Multifactorial Biomarkers for “Talk and Deteriorate” after Head Trauma Identified Using Machine Learning.” *Neurologia medico-chirurgica* 65 (2025): 568 - 575.
22. Kim, Jung-Hoon et al. “Progressive Neurological Deterioration in Mild Traumatic Brain Injury with Acute Intracranial Hemorrhage: A Single Center, Retrospective Observational Comparative Study.” *The Nerve* (2018): n. pag.

